

Live surgery - 1

- Case: Tri malleolar fracture left ankle(supination external rotation type)
- Procedure: ORIF with plates and screws left ankle



Patient Details

- Pain at **left ankle** and inability to bear weight over left lower limb
- H/O Slip and fall at home 1week back
- Diabetic on oral hypoglycemic drugs

Clinical examination

Left ankle

- Swelling over **left** ankle+
- Skin – wrinkle sign +
- Tenderness +
- Crepitus +
- Abnormal mobility+
- No neurovascular deficits
- Active toe movements+
- Sensation intact



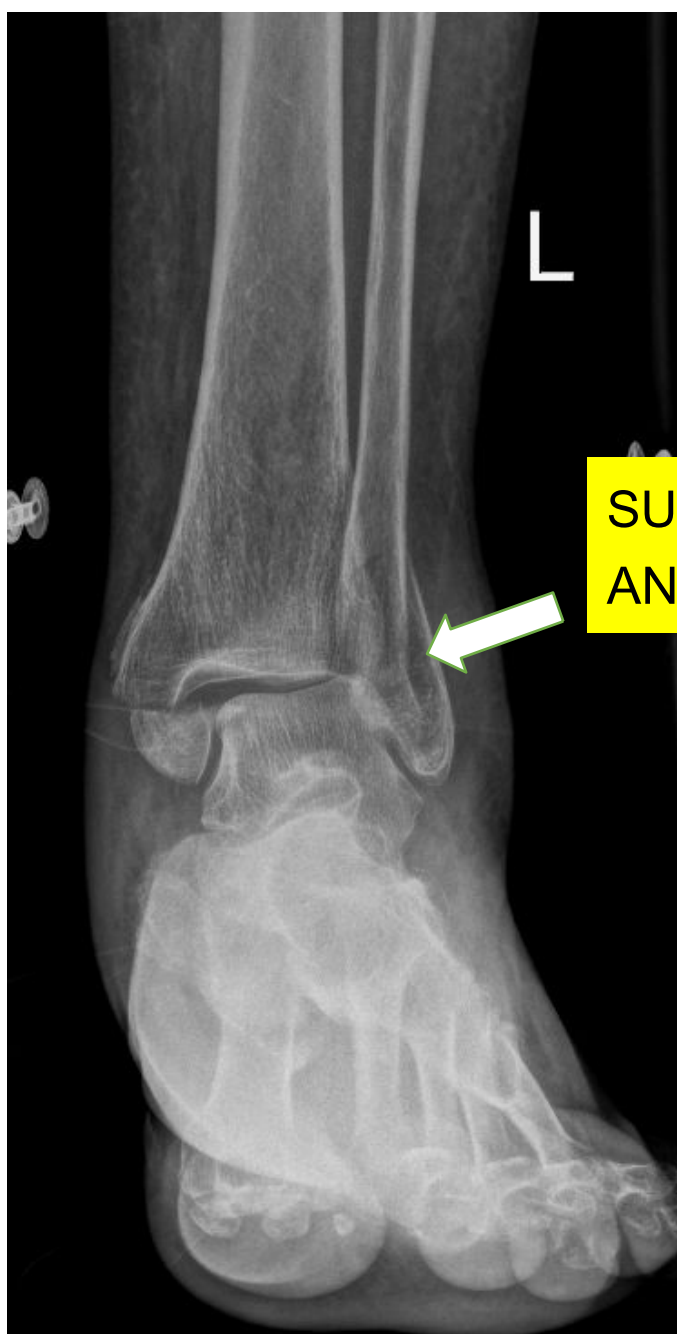

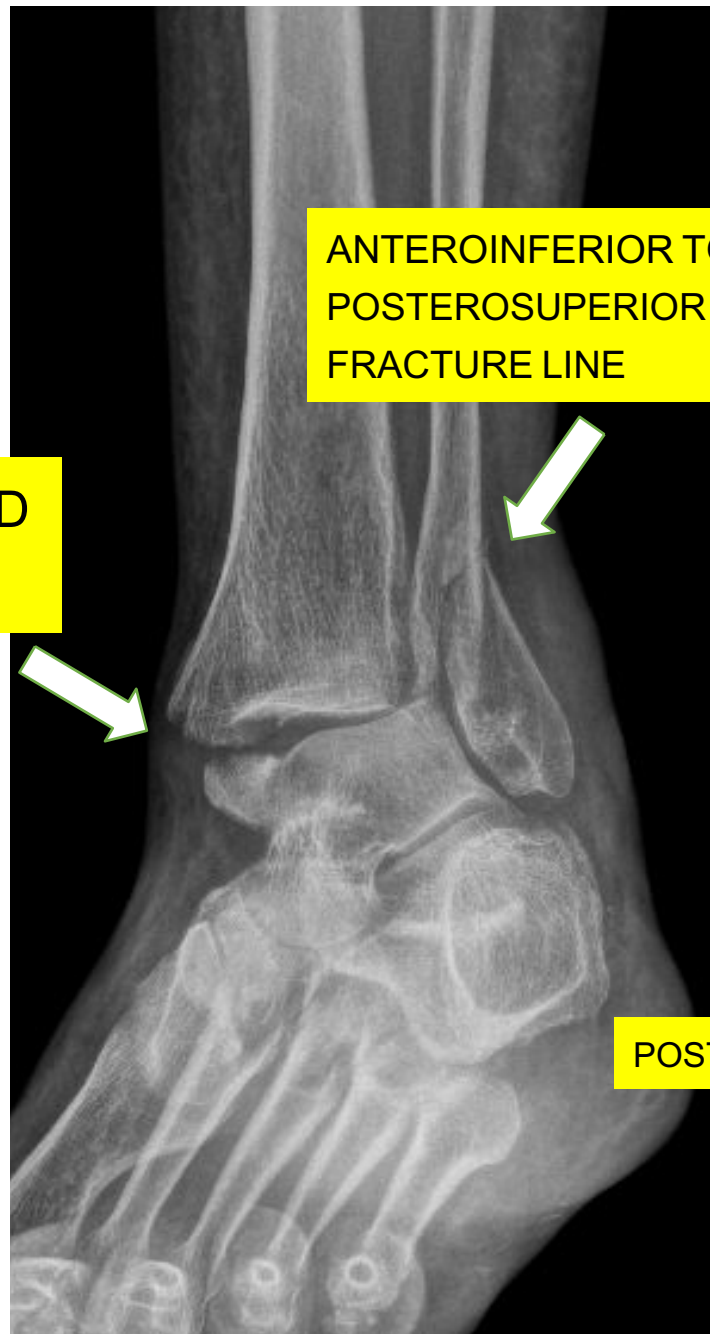

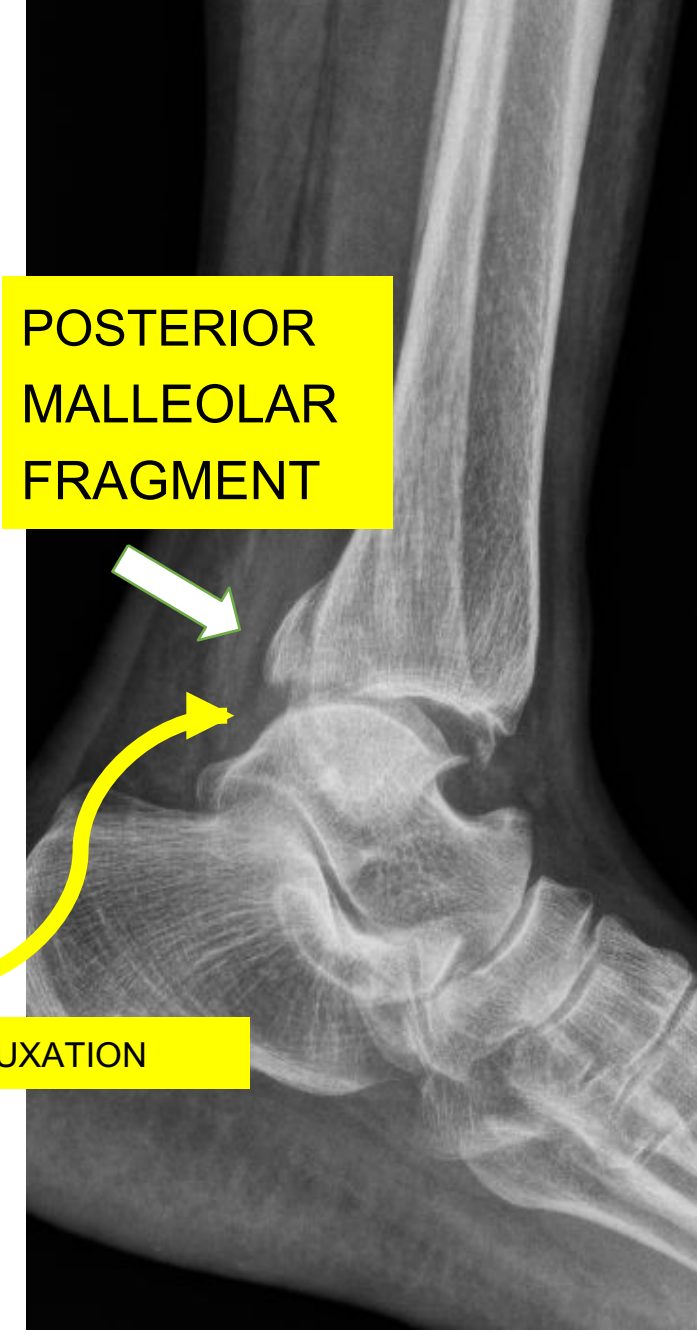

SHORT
OBLIQUE
FRACTURE



POSTERIOR
MALLEOLAR
FRAGMENT



SUPINATION
EXTERNAL
ROTATION
INJURY



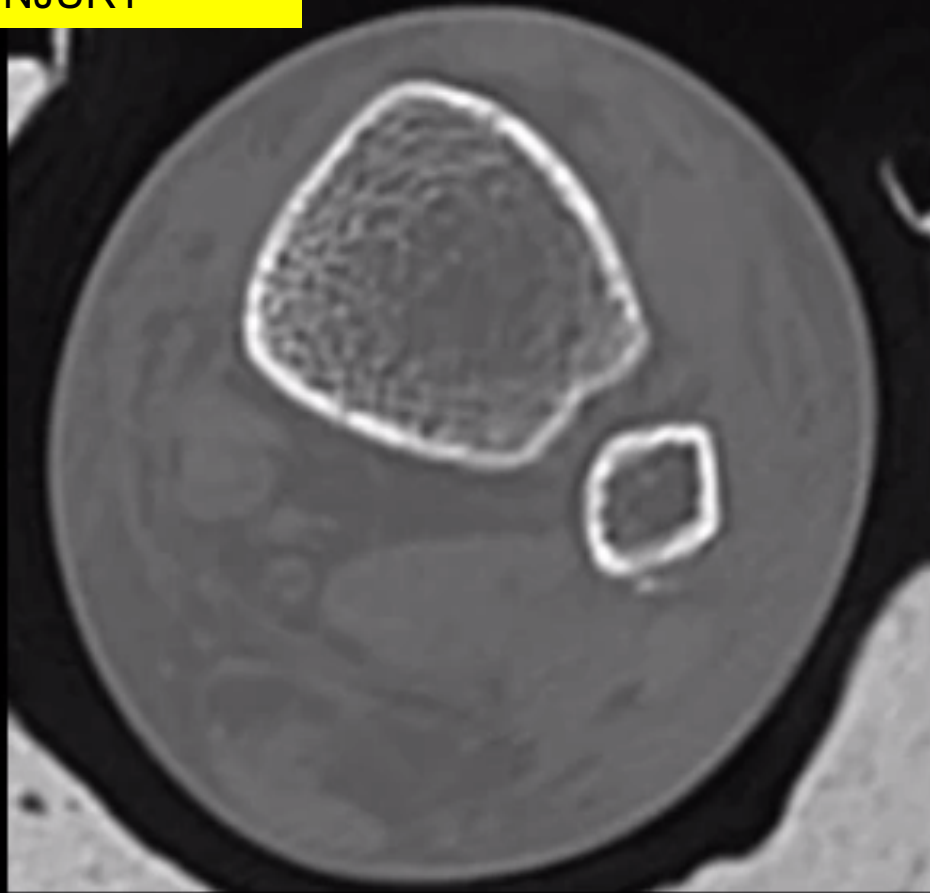

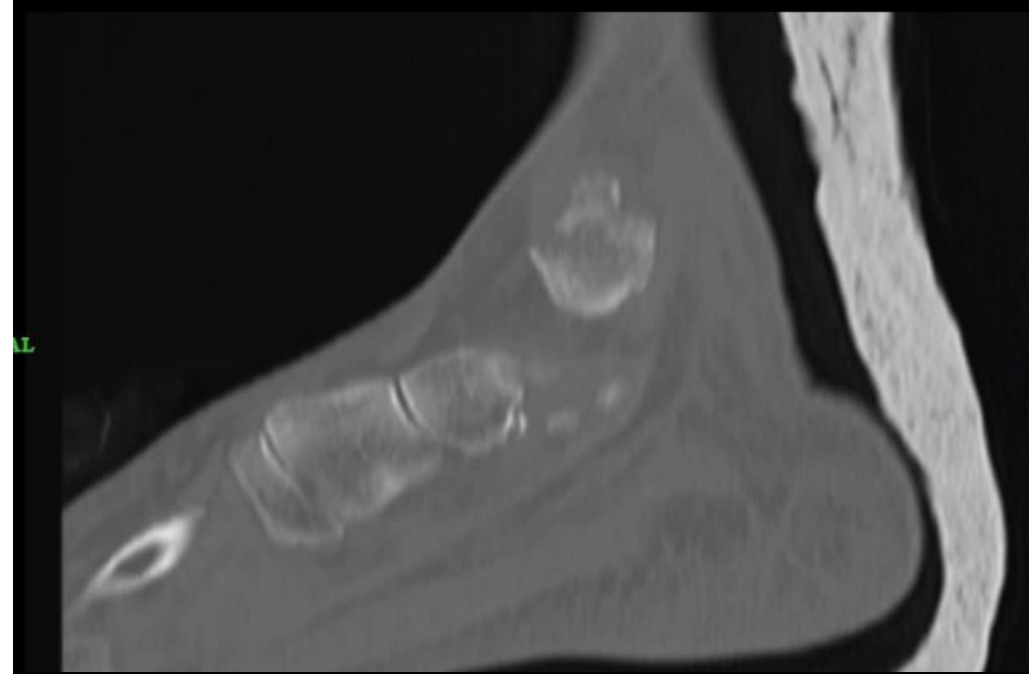

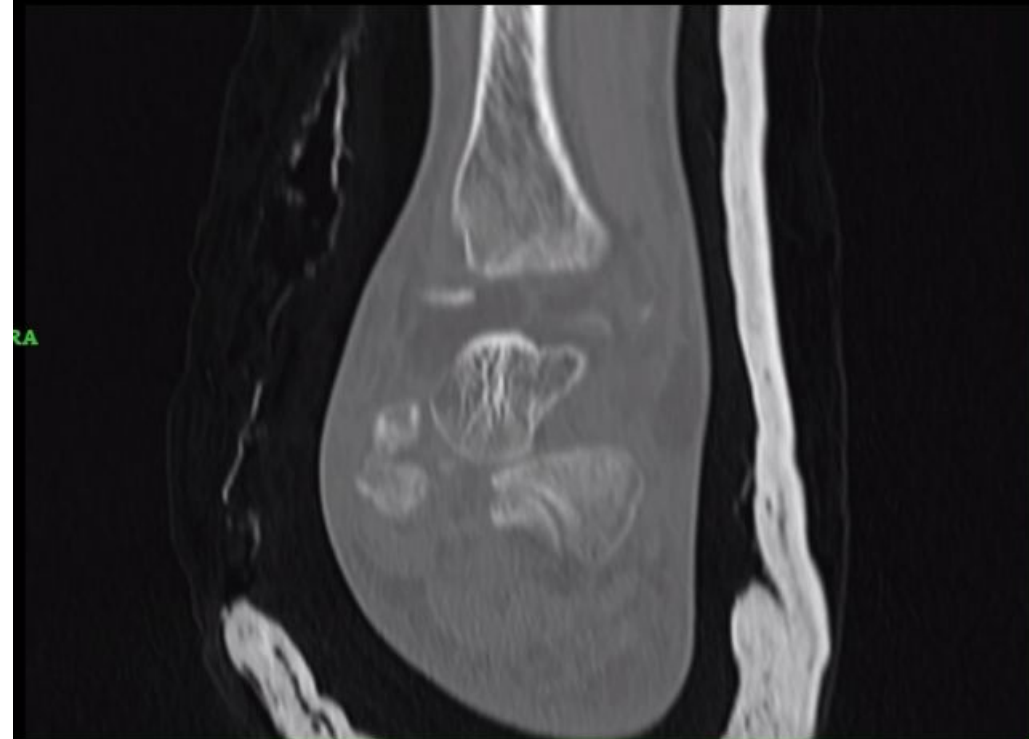

SUPINATION
EXTERNAL
ROTATION
INJURY

Ganga Medical
F 57 112
DoB: Apr
Ex: Apr 1

MINIMAL
SUBLUXATION OF
TALONAVICULAR
AND
CALCANEOCUBOID
JOINT

0s/HE+ 6.2mm/rot
0.625:1/0.62sp

Acc:



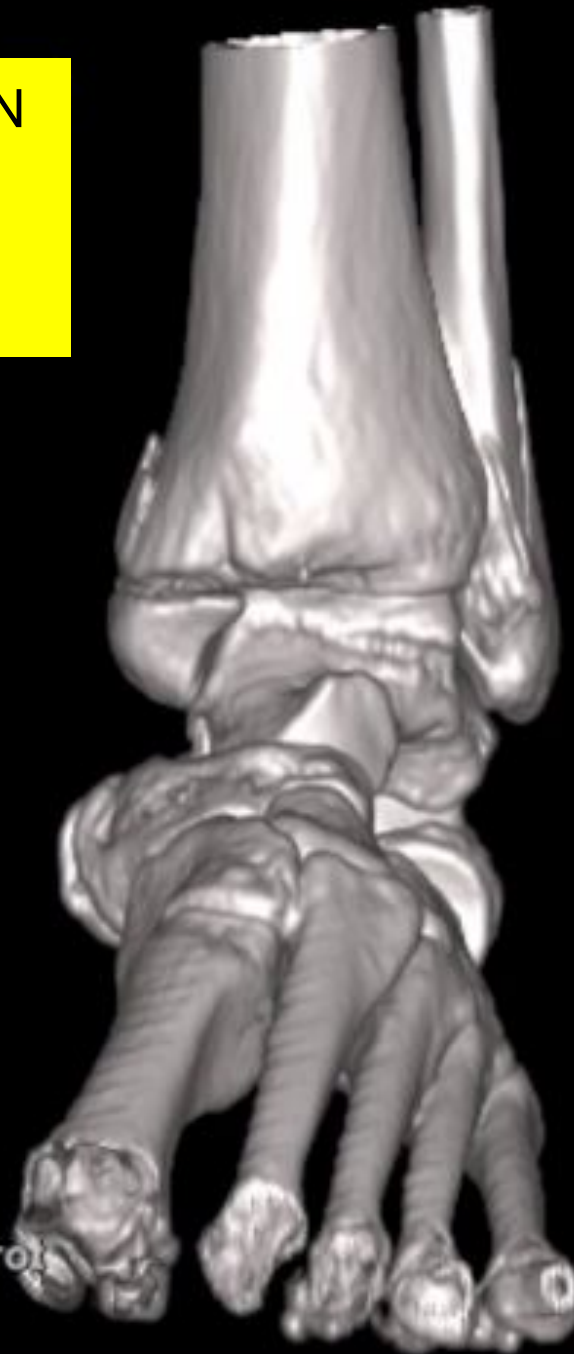

Plan -

- Surgeon: Dr Devendra A
- Moderators : Dr Abhijith B, Dr Major. K Kamalanathan
- Case: Tri malleolar fracture left ankle
- Procedure: ORIF with plates and screws left ankle

