

Live surgery - 2

- Case: Intraarticular displaced calcaneal fracture right heel(Sanders type 4)
- Procedure: ORIF with plating – extensile lateral approach



Brief history

- Complains of pain and swelling of **right heel** & inability to bear weight over right lower limb
- History of fall from stairs 1 week back
- No comorbidities

Clinical examination

Right foot

- Swelling over **right** heel+
- Skin condition normal
- Tenderness +
- Crepitus +
- No neurovascular deficits
- Active toe movements+
- Sensation intact

R

TONGUE TYPE
COMPONENT



DISPLACED
COMMINUTED
INTRAARTICULAR





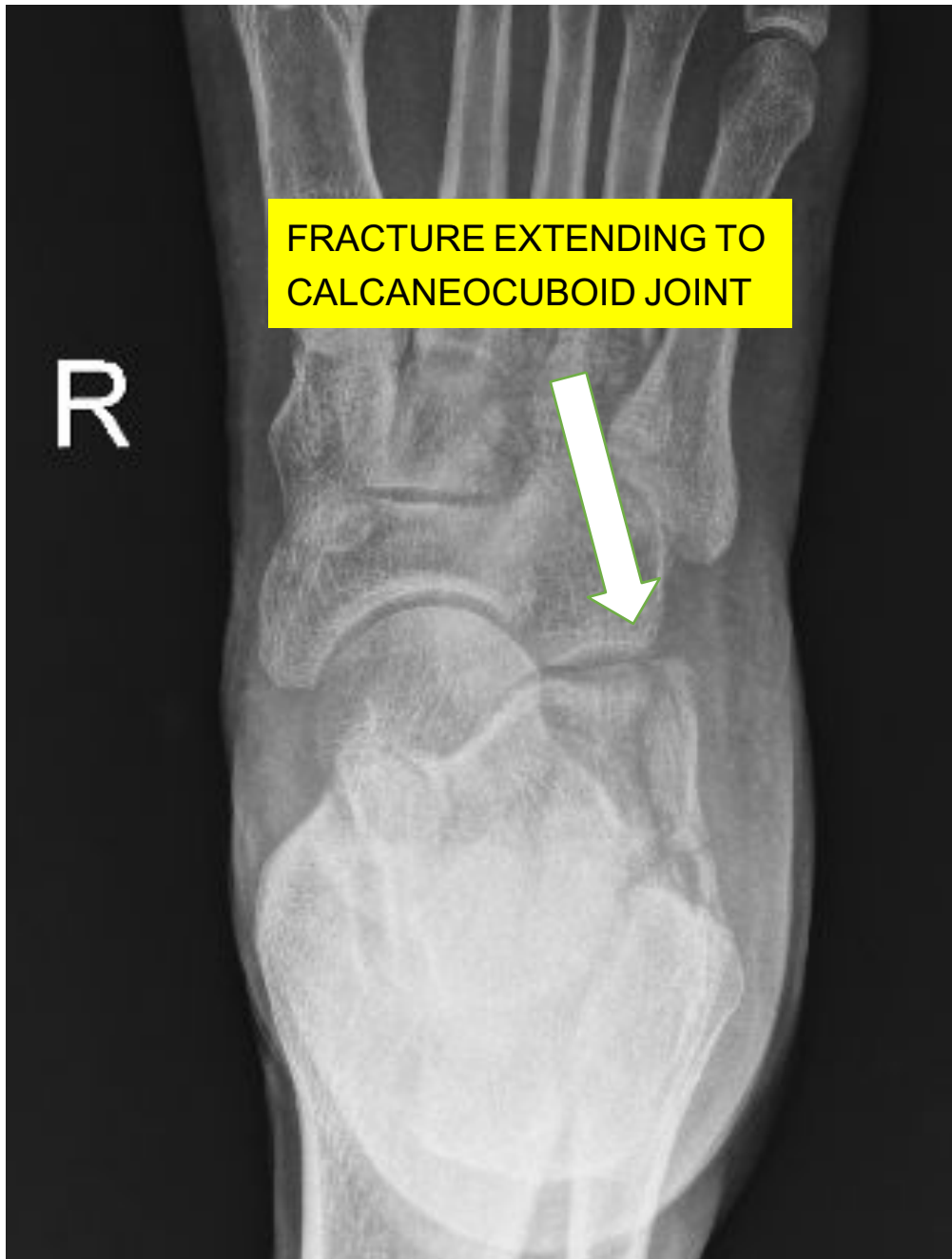

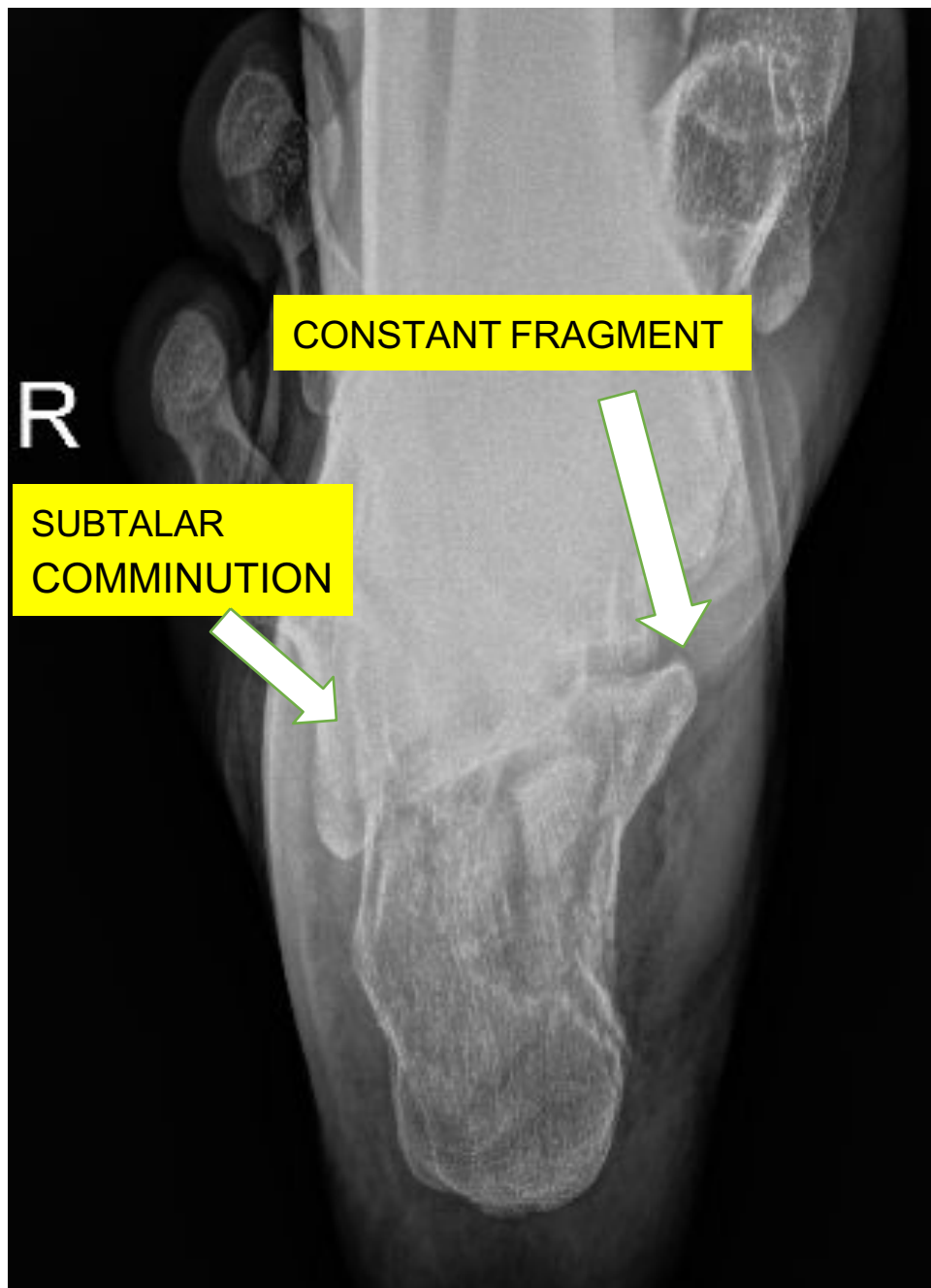

CORONAL



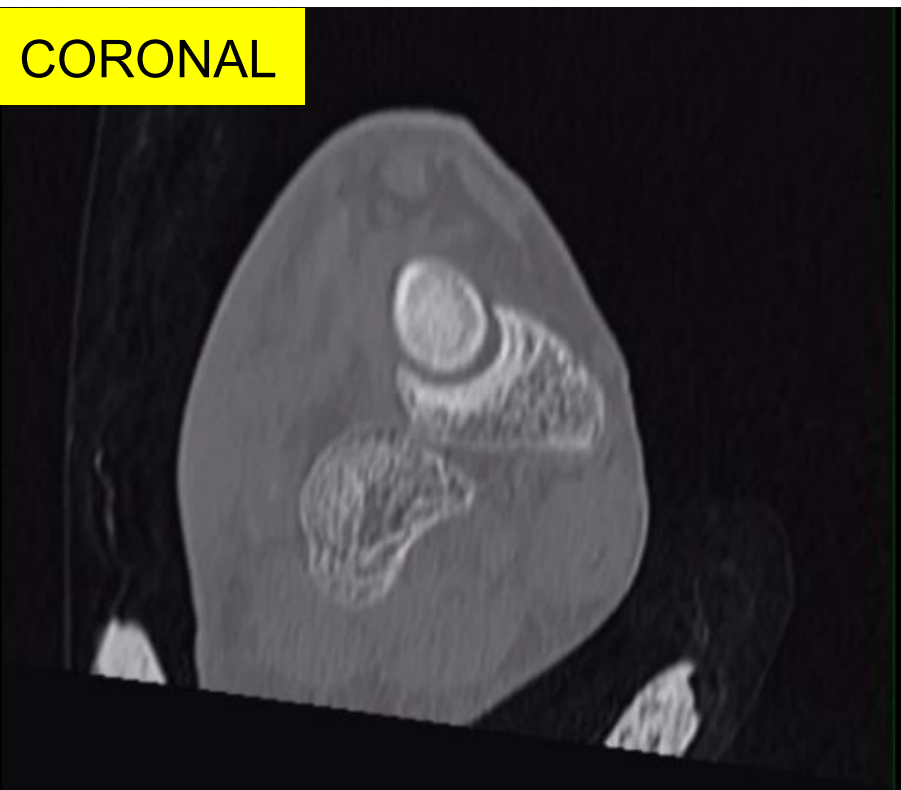

SAGITTAL



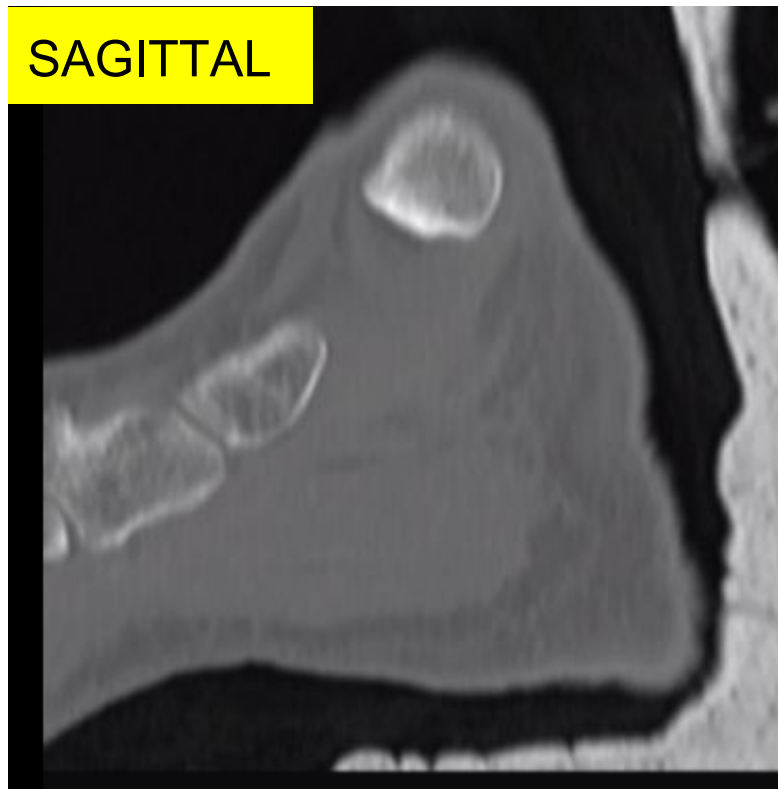

AXIAL



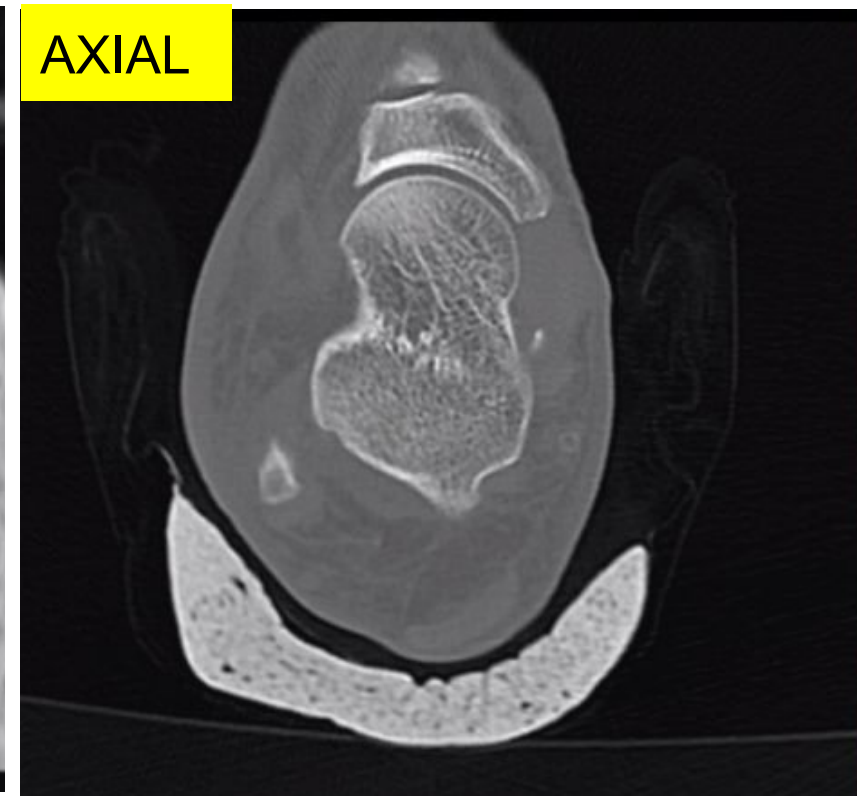

3D

/E/SS40 No Filter

Ex: Apr 11 2025

A
S
R

P
I
L

No VOI

kV 120

mA 65

Rot 1.00s/HE+ 6.2mm/rot

1.2mm 0.625:1/0.62sp

Tilt: 0.0

11:24:57 PM

359/10

Acc202503077

DE

23:2



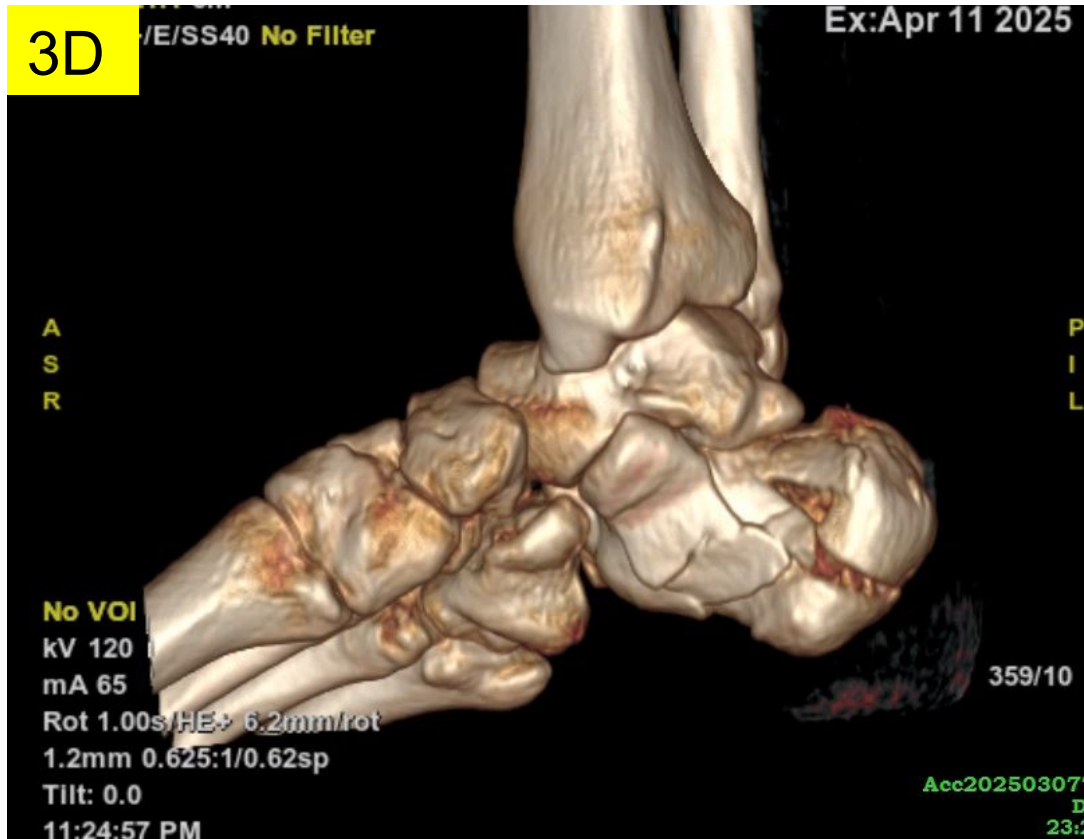

Plan -

- Surgeon: Dr Velmurugesan
- Moderators :Dr Kamal Dureja, Dr Nasef Mohamed
- Case: Intraarticular displaced calcaneal fracture right heel(Sanders type 4)
- Procedure: ORIF with plating – extensile lateral approach

